## SHORT COMMUNICATION

# CONTINUOUS ILLUMINATION AND OOGENESIS IN ALBINO RABBITS

W. HASAN, P. CHANDRA AND J. N. PRASAD

Department of Physiology, Jawaharlal Nehru Medical College, Aligarh Muslim University, Aligarh (U.P.)

(Received on March 10, 1981)

Summary : Photo periodism is probably a phenomenon of natural selection. The critical period of ovulation can be adjusted to the environmental condition such as exposure to continuous illumination (LL) at constant temperature. Many investigators have also observed that blindness in girls causes early menarche while opposite results are obtained in rats. The present study was based upon the changes in circadian rhythm of ovaries of albino rabbits, by exposing the animals to continuous illumination through an electric bulb of 100 watt kept at one metre distance, at 37°C, vaginal smear showed constant estrus. It was observed that degenerative changes started appearing in the histology of ovaries from first week of experiment. Degenerative changes were gradual and led to complete metaplasia or atrophy of ovary.

Key words: persistent estrus

continuous illumination(LL) and ovaries polycystic ovary

### INTRODUCTION

Androsteom (500 B.C.) (1) described phototatctic movements in plants. Changes in the usual diurnal rhythm induce endogenous changes in the functional chemistry of cells and behaviour of organism (8, 14). Seasonal variations and changes in normal light and dark ratio (14:10) controls the onset of mating behaviour and vaginal cornification (2, 19) gonadal development and activity, (12, 13, 15, 16, 17, 20) Exposure to LL can cause delay in ovulation (2) and critical period in P.M.S. treated rats, (3, 5, 6, 21).

### MATERIAL AND METHODS

Female albino rabbits weighting 1 kg were isolated in separate cages and were fed upon soaked gram and water ad lib. Animals were divided in following two groups.

280 Hasan et al.

July-September 1981 Ind. J. Physiol. Pharmac,

Group I (Standard): 20 female albino rabbits exposed to normal L.D. (14/10) ratio.

Group II : 20 female albino rabbits were exposed to continuous illumination for 24 hours with 100 watt., flourescent bulb kept at one metre distance. Temperature was maintained at 37°C. Rabbits from each group were sacrificed after every 3rd day from the beginning of experiment till the end. Gonads were taken out and were fixed in Bouin's solution. Endometrial biopsies were not studied.

Permanent microslides of transverse section of ovaries obtained were prepared and studied under low and high power objective of compound microscope (eyepiece-10 x).

### RESULTS

The present study reveals that the ovaries of albino rabbits looked bigger in size with multiple follicles and cysts. Histological studies presented a picture of polycystic follicle with single granulosa cell layer (Fig. 1-G).

It was not possible to differentiate the normal structure of oocyte with cumulus oophorus and granulosa cells. Interstial tissue was packed with mitotic cells.

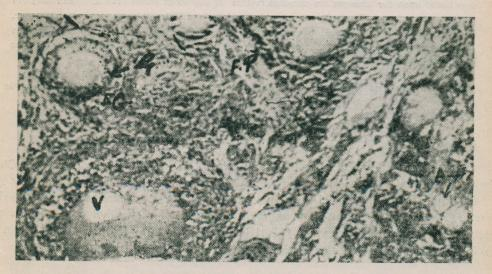

Fig. 1 : Polycystic ovary (430%)

AF	-	Atresic Follicle, BV = Blood Vessel
F.T	-	Fibrous Tissue, G - Granulosa Cell laye
V	-	Vacuoles in oocyte

Illumination and Oogenesis in Albino Rabbits 281

#### Volume 25 Number 3

Many follicles were vesicular, had vacuoles (V) and theca granulosa cell layer, interstitial tissue was abundant with many blood vessels and fibrous tissue. Very few follicles had standard mature follicular configuration.

Microslides during 2nd week showed intense proliferation with thick capsule (Fig. 2–FC) and indistinct germinal layer. Number of primordial and atresic follicles were dominant (Fig. 2). There was intensive mitotic cell division in medulla.

### Histological findings during 3rd week :

Fig. 2 presented almost similar picture, cortex was thick and it became difficult to define cellular details of germinal epithelium. Zona Pellucida or cumulus oophorus were not seen. Oocytes looked like a compact mass. There was no antrum folliculi. Major part of ovary was made up of medulla.

*Histological findings* : during 4th week, oocyte was completely degenerated and became asymmetrical alongwith cavities surrounded by single granulosa cell layer (Fig. 2). Most of the follicles were small. In medulla mitosis (M) and fibrosis, was intensive, a tresic follicle (A) and hyaline patches were also found.

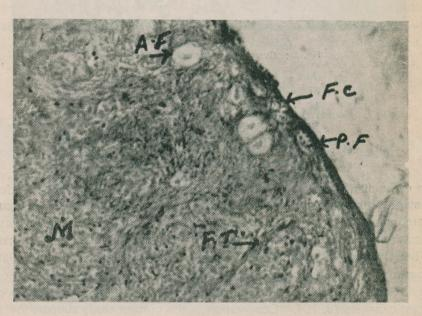

Fig. 2 : Degenerating ovary (330) AF = Atresic Follicle, P.F = Premordial follicle F.T. = Fibrous Tissue, F.C. = Fibrous Capsule M. = Mitotic Medulla 282 Hasan et al.

July-September 1981 Ind. J. Physiol. Pharmac,

T.S. of ovaries after 7th week : Size of ovary was markedly reduced. In some specimens granulosa cells showed columnar metaplasia (Fig. 3-M.P.).

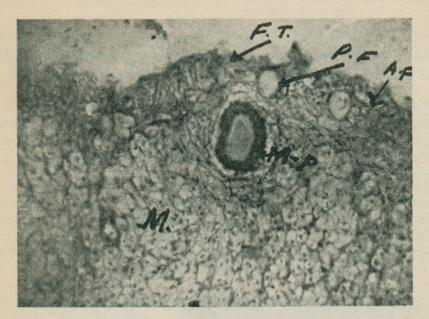

Fig. 3: Ovary showing metaplasia (430x)

AF	=	Atrasic Follicle
FT	=	Fibrous Tissue
Μ	=	Mitotic Medulla
MP	=	Metaplasia
PF	=	Premordial Follicle

### DISCUSSION

The early changes after LL had the tendency, on one hand towards degeneration, while excessive mitosis and increased number of premordial follicles probably suggests that excessive amount of estrogen was produced and ovary was trying to compensate and undo the degeneration. Polycystic ovary alongwith virilism and increased 17-ketosteroid in urine has been described as a sign of atresia and degeneration. Pituitary gland secretes increased amount of Gonadotropic hormone (18) which can stimulate oogenesis, mitosis of interstitial tissue and estrogen production. Sexual periodicity has also been cited alongwith polycystic ovaries (9, 10). Observation of the present study support the above postulate and findings of many other investigators who have suggested that imbalance in normal regulation of gonadotropins, induce the degenerative changes leading to atresia and ovaries resemble Stein Leventhal ovary (8, 9, 11).

Illumination and Oogenesis in Albino Rabbits 283

Volume 25 Number 3

Appearance of polycystic ovary suggests that cyclic pattern of gonadotropins release was abolished leading to disharmonic development of oogenetic apparatus. Continuous stimulation of gonads by gonadotropins produced degenerative changes. Most striking finding was the appearance of two kinds of follicles. First type, with well developed theca, hyperplastic and active granulosa cell layer without cumulus oophorus, suggesting hyperplastic interstitium. The second type of changes found were vesicular and atrestic follicles with intense fibrosis, suggesting degeneration. Takawakis (22) has cited that ovaries exposed to L,L. were comprised of anovulatory follicles, some of which were cystic and contained no corpora lutea. Hormonal imbalance leading to polycystic ovaries has already been cited (19, 10). Similar results were obtained in our studies. Further it was observed that prolonged exposure to LL induced metaplasia similar to metaplasia observed by Bern (4).

*Conclusion* : Continuous illumination induces degenerative changes in albino rabbits with polycystic ovary and other degenerative changes such as metaplasia of follicular epithelium. Perhaps during gonadotropins tried to compensate degenerative changes, but prolonged exposure lowered the blood level of gonadotropin. Hence it is concluded that continuous illumination is deterimental to oogenetic apparatus of albino rabbit. Continuous illumination during first 2 days make the ovary hyperplastic but anovulatory. This anovulatory sex cycles in females is one of the aims of family planning. Late changes need further investigations to explore the chances of reversal of physio-anatomy of ovary.

### REFERENCES

- 1. Androsteom. Cited by Erwin Bunning. The Physiological clock, circadian rythm and biological chronometry (2nd ed) English University Press London P 14, 1973.
- 2. Aschoff, J. Cited by Charles et al. in delay of ovulation caused by exposure to continuous light in immature rats treated with pregnant Mare's Serum Gonadotrophy. Endocrinology, p. 86, 611, 1970.
- 3. Bernardo, A. Houssay. Human Physiology Mc Grawhill London, New York, p 656, 1955.
- Bern, H.A. Effect of long continued effect of estrogen treatment Male Dutch Rabbit. Cancer Rec., 9: 65, 1949a.
- 5. Charles, E.Mc. Camark and Bruce Benin Delay in Ovulation by exposure to continuous illumination in immature rat treated with P.M.S. *Endocrinology*, **86** : 611, 1970.
- 6. Critchlow, V. In Nalbandow A.V. (ed.) Advances in Neuro-Endocrinology, University of Illinois Press, Urbana, p. 377, 1963.
- 7. Everett, J.W. and C.H. Sawyer. A 24 hours periodicity in L.H. release Appratus of female rat by barbitural sedation. *Endocrinology*, **47**: 198, 1950.
- 8. Erwing Bunning. The physiological clock circadian rythm and Biological Chronometry (II edition) English University Press, London, p. 186, 1973.
- 9. Frank, H. Netter. The CIBA collection of Medical illustration Reproductive system. Vol II, p. 75, 78, 79, 26B, 1970.
- Frank, H. Netter. The CIBA collection of Medical illustration. Endocrine system and selected matabolic diseases. CIBA Publication department, 556 Moris Avenue, submit N J 07901, New York, USA, Vol 4, P. 11, 29, 121, 131, 1970.

284 Hasan et al.

July-September 1981 Ind. J. Physiol. Pharmac.

- 11. Fiske, V.M. Effect of light on sexual maturation eastrus cycle and enterior pitutory of Rat. Endocrinology, 29: 187, 1941.
- Fiske, V.M. and R.O. Green. Neuro secretary activity in Rats under conditions of LL & DD. Endocrinology, p. 64, 175, 1959.
- Hemingson, A.M. and N.B. krarup. Rythmic diurnal variations in the estrus phenomenon or rats and their suscibility to light and dark ratio. Det Kgl. Dan. K 1. Vedensk. Sel. Sk. Biol. Med., 13: 1, 1937.
- Mc.Millam cited by Eravin and Burnning, the physiological clock circadian rhythms and Biological chronometry (Ind edition) English University Press, London, p. 98, 1973.
- 15. Marshall, F.H.A. The coonnian lecture: sexual periodicity which determines it. Phil. Trans., 226: 423, 1936.
- 16. Marshall, F.H.A. Physiology of Reproduction 2nd, ed. Longman Green, London, 1924.
- Marshall, F.H. (1937) cited by Reproduction in domestic animals edited by H.H. Cole and P.T. Cupps, Department of Animal Science, University of California Davis, California, Acad. Press, New York and London, P. 474, 1969.
- Murthy, A.S. and B. Agnes. Russfield Endorcine changes in two strains of Mice exposed to constant illumination. Endocrinoogy, 86: 914, 1970.
- 19. Price, De Nat. Cancer cited in Delay in evulation by exposure to continuous illumination in immature rat treated with P.M.S. *Endcorinology*, **86**: 611, 1970.
- Rowan, W. Relation of light to bird migration and developmental changes. *Nature, London,* P. 115, 494, 1925. Cited in Reproduction in domestic animals. ed. Coole & Cupps on P-487, Academic Press, New York, 1969.
- 21. Strauss, W.F. Neural timing of ovulation in immature rat treated with Gonadotropin Ph.D. Thesis, Wisconsin, 1964.
- 22. Takewaki, K.E. Experimenta 18: 1 in Endocrine changes in two strains of mice exposed to constant illumination. Endocrinology, 86: 914, 1970.